

PRIMARY ANASTOMOSIS VERSUS DIVERTING COLOSTOMY AN EXPERIMENTAL STUDY IN RATS

Aly Saber Mohammed A Gad and Sherif H Farrage

Port FouadG eneraH ospitaD epartment & enerals urgerly ort Fouald ort Salid gypt

ABSTRACT

Anastomotic dehiscence, following colorectal surgery is a significant cause of morbidity and mortality and is responsible for one-third of deaths following colorectal surgery. Primary repair in a contaminated field was thought to be associated with leakage from bowel anastomosis but peritoneal contamination did not have any effect on hydroxyproline levels or the tensile strength of primary anastomosis in either the large or small bowel 4 days after surgery. In the present study we are aiming to assess the value of the covering colostomy. All surgical maneuvers were conducted in the special laboratory of department of surgery, faculty of veterinary medicine, Suez-Canal University, Egypt. 40 male Sprague-Dawley rats were used and divided into two groups. Surgical procedure in Group A was done as end-to-end single layer extramucosal anastomotic construction. Colostomy fashioning was performed as a loop colostomy in Group B. Our data as regard to mortality rate, anastomotic failure and manometric study suggested that diverting colostomy had no beneficial effect on operative outcome than primary anastomosis and we concluded that primary anastomosis could be performed in most left colonic anastomosis with satisfying results.

INTRODUCTION

Anastomotic dehiscence, following colorectal surgery is a significant cause of morbidity and mortality and at least one-third of deaths were attributed to anastomotic leakage (Egger et al, 2001). Healing of intestinal anastomoses and in particular the development of early postoperative anastomotic strength may be compromised by numerous technical, local and systemic factors (Ender, et al. 2001). Primary repair in a contaminated field was thought to be associated with leakage from bowel anastomosis. For this reason, major surgical textbooks have stated that primary repair has a very limited or no role in the face of peritoneal contamination (Makela, et al .2003). Novel findings suggest that a diverting colostomy may increase intestinal leakage after anastomosis formation in the rat colon. Thus, the role of proximal colostomy in the protection of colorectal anastomosis needs to be reevaluated and further investigations are required to resolve the influence of surgical defunctioning on intestinal healing (Mansson et al. 2000).

To investigate the appropriate surgical method that should be selected in the localized fecal peritonitis due to colonic injuries, colonic injuries were performed in rats and the repairs were carried out after 24 hours. If the injured or perforated colon is surrounded by the organs and so the generalized peritonitis is avoided, primary anastomosis would have similar results with colostomy despite fecal contamination and prolonged intervention time (Kayaalp, et al.2003). In the present study, the author is aiming to assess the value of the covering colostomy.

MATERIALS ANDMETHODS

In the present study male Sprague Dawley rats were used and housed five animals to a cage with the appropriate diet and water provided ad libitum Rats were observed for several days to ascertain health before operations and divided into two groups for study [rats for each]

Corresponding a uthor C onsultants urgeon Alysaber@ gmail com Mobile

Port Fouad General Hospital Department of general surgery Port Fouad Port Said Egypt

Lecturen & urgeryF acultyo N ursing U niversityo P ort Said



All surgical maneuvers were conducted in the special laboratory of Department of Surgery & Anaesthiology in the Faculty of Veterinary Medicine, Suez-Canal University, Egypt. Male rats having an average weight 250-300 grams of Sprague-Dawley species, obtained from the documented animal house of the Faculty of Veterinary Medicine,, Suez-Canal University.

Local ethics committee for the use of laboratory animals approved all experimental procedures. Appropriate animal care and use were performed according to implementation and compliance with the Animal Welfare Act.

Rats were divided randomly into two groups colonic anastomosis with group A n defunctioning colostomy and group B n colonic anastomosis without colostomy

Anesthesia

The anesthesia was induced with i.m. Ketamine (50 mg/kg), and xylazine (6 mg/kg), and conducted by a specialized teamwork of the Department of Surgery & Anaesthiology in the Faculty of Veterinary Medicine, Sues-Canal University (Saber, 2010).

Anastomotic construction was done as end to end single layer extramucosal technique with eight interrupted sutures using prolene as described by figures and colostomy fashioning was erformed all oop olostomy figure

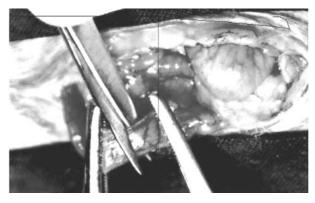

An intraoperative photograph showing division of the colon prior to an astomosis

Allr atsw ereo bservedi nt hep ostoperative period and data were collected day by day and saved as soft ware files for later evaluation In the present study

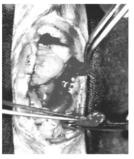

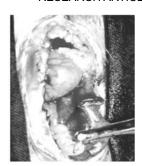

An intraoperative photograph showing the start and the finish of an astomosis

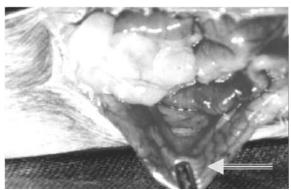

F igure A ni ntraoperative hotograph howing he fashioning of loop colostomy

no anti biotic was administered to rats in neither the pre operative intraoperative nor the postoperative periods Also no parenteral feeding was allowed and early oral feeding was started

After the scheduled two week post operative period all survived rats were reopened for second look laparotomy through a left sided curvilinear laparotomy incision to detect anastomotic leakage and for manometric study by measuring both bursting pressure and breaking strength which are the minimal force exerted to cause anastomotic perforation and it was measured as described previously (Saber,2010. Ikeuchi et) and the maximal force needed to disrupt the anastomosis . Previous experiments have a demonstrated that measurement of the bursting pressure does not interfere with measurement of ____ breaking strength of the same anastomosis \(\bar{2}\) (Saber, 2010. Ikeuchi et al). (figure





Figure A postoperative photograph showing the bursting pressure breaking strength values air bubbles denote colonic segment perforation

RESULTS

No operative deaths were noted in either group Two rats belonged to the colostomy group A died prematurely by the day of experiment while threed iedo fg roup Bandallt hef ivera tsw ere excluded from the study The overall mortality was of rats for roupA a nd wo ing roupB I ing roup A mortality rate was while in group B it was P≥

All rats with excessive leak or fecal peritonitis showed clinical signs of toxaemia and pictures of intra abdominal sepsis as lethargy with diminished otop owerl oso a ppetitel oso & ye luster and pilo erection Those passed the two week postoperative period experienced rather normal attitude and activity No intra abdominal leak could be found during the second look laparotomy

DISCUSSION

An interesting experimental work found that anastomotic leakage was markedly increased in rats witha d ivertingc olostomyu pt o a ndw as associated with a higher mortality rate compared to control animals Mansson et . This means that leakage from colorectal anastomosis am ajoc oncerno s urgeons ut o he fact that the rate of clinically apparent anastomotic leakage as reported in many studies was as high as percent Ender, et al.2001 and Makela, 2003) The overall mortality in the present study was rats f og roupA a nd f og roupB I ng roupA m ortality while in group B it was rate was Our data came in concordance with data of studies of similar interest as well as clinical

All rats, with excessive leak or fecal peritonitis, showed clinical signs of toxaemia and pictures of intraabdominal sepsis as lethargy with diminished motor power, loss of appetite, loss of eye luster and piloerection. Those passed the two-week postoperative period, experienced rather normal attitude and activity. Severe abdominal infections are accompanied with a high level of endotoxin production, resulting in the socalled systemic inflammatory response syndrome (SIRS), which is often complicated by multiple organ failure (Parc, et al.2000). Our observational data met with those reported in rats of sepsis induced experimentally by caecal ligation and puncture, exhibited symptoms and signs of sepsis, including lethargy, piloerection, decreased grooming, and diarrhea (Yang, et al. 2003).

No intra abdominal leak could be detected at the second look laparotomy but we could not exclude the occurrence of leak before re laparotomy. As leak may be clinically evident or suspected clinical anastomotic leakage was confirmed by laparotomy and clinically suspected anastomotic leakage was confirmed only by contrast radiography In patients with anastomotic leakage death occurred in of patients Parc et al and Alves et al

Dehiscence of intestinal anastomoses is mostly seen during the first week after operation. Immediate postoperative wound strength mainly depended on the ability of extracellular matrix components, particularly collagen fibers, to retain sutures. After this initial period, wound strength should be restored to the levels of uninjured tissue by deposition of new collagen fibers, produced by fibroblasts under direction of both the cellular and humoral immune system. Consequently, disturbed connective tissue metabolism may induce poor wound strength (Månsson, et al. 2002 and Makela, et al .2003)).

Until now, we couldn't find any data comparing the manometric values in general, and colonic anastomotic healing depends on the balance between collagen synthesis and degradation; however, the role of collagen breakdown in wound healing is still not well understood (Ender, et al. 2001. Kiyama, et al. 2001).

In colostomy group, rats showed lower values of both bursting pressure and breaking strength [16712.04 and 1944.18] than those of primary



anastomosis [17313.03 and 2078.37]. Despite being different, these values were not significant p =1 in case of bursting pressure and in breaking strength measurement.

Our data were in concordance with that reported by Tornqvist and colleagues Tornqvist, et al.1990) as they said that after a week their control group showed a significant increase in both anastomotic strength and collagen content that was not observed in the colostomy group The absence of increase in anastomotic strength in the colostomy group had no adverse effect on anastomotic healing as judged by complications

We ould uggest hat he owen alues 5 oth bursting pressure and anastomotic strength may be due to decreased collagen content in the excluded colonic segments Kissmeyer Nielsen et al found that hydroxyproline content of excluded colon as well as the breaking strength of the defunctioned colon decreased Also hey eported hap roximal at he olostomy ite there was no differences in the hydroxyproline content or biomechanical strength and they concluded that defunctioning of the left colon in rats leads to deterioration in the biomechanical properties caused by a lesser content and a decreased quality in the collagen of he eft olon

CONCL USION

The main dilemma of colonic surgery remains appropriate patient selection for primary anastomosis. The author found no benefit for diverting colostomy over primary anastomosis as regard to mortality anastomotic integrity or manometric values. Primary repair may be a safe method of managing unprepared colon presentations in carefully selected patients.

ACKNOWLEDGEMENTS

The author would like to thank Mrs Mervat Kamel for her support in preparing in editing this manuscript and figure processing

REFERENCES

- Abete M, Ronchetti V, Casano A, Pescio G. (2003). Anastomotic leakage after traditional surgery of the colon and rectum Minerva Chir
- AlvesA P anisY and Pocard M Management of anastomotic leakage after nondiverted large bowel resectionA nC ol\$ urg

- Egger B, Inglin R and Zeeh J. (2001). Insulin-like growth factor I and truncated keratinocyte growth factor accelerate healing of left-sided colonic anastomoses. Bf S ur, 88 (1), 90-98
- Ender F, Labancz T, Furka I and Gamal EM.(2001). Effect of pentoxifylline on the healing of experimental anastomosis of the left colon in rats. Magy Seb ;54(3):185-90.
- Ikeuchi D Onodera H and Aung T Correlation of tensile strength with bursting pressure in the evaluation of intestinal anastomosis. D ig Surg
- Kayaalp C Balkan M Aydin C Oner K
 Comparison of primary colonic anastomosis and
 colostomy in experimental localized fecal
 peritonitis. Ulus Travma Derg
- Kissmeyer-Nielsen P, Christensen H, Laurberg S. (1993). Decrease in collagenous proteins and mechanical strength of distal colon after diverting colostomy in rats. In C olorecta D is. 8(3):120-4.
- Kiyama T, Onda M and Tokunaga Al.(2001). Effect of matrix metalloproteinase inhibition on colonic anastomotic healing in rats J Gastrointest Surg. 5 (3):303-11
- Makela JT, Kiviniemi H, Laitinen S. (2003). Risk factors for anastomotic leakage after left-sided colorectal resection with rectal anastomosis. Dis Colon Rectum **46(5)**:653-60.
- Månsson P, Zhang XW and Jeppsson B .(
 Anastomotic healing in the rat colon: comparison between a radiological method, breaking strength and bursting pressure. Int C olorectalD is
- Mansson P, Forkb T and Blomqvista P. (2000). Diverting Colostomy Increases Anastomotic Leakage in the Rat Colon. Eur Sur Re **32**:4:, 246-250.
- Par& F rileuxP and Schmitt Gl Management of postoperative peritonitis after anterior resection: experience from a referral intensive care unit.Dis Colon Rectum
- Saber A. Effect of honey versus intergel in intraperitoneal adhesion prevention and colonic anastomotic healing A randomized controlled study m atsl nJS urg
- Tornqvist A, Blomquist P, Jiborn H, Zederfeldt B. (1990). The effect of diverting colostomy on anastomotic healing after resection of left colon obstruction. An experimental study in the rat. In J C olorecta D is **5(3)**:167-9